FOCUSED ECHOCARDIOGRAPHY



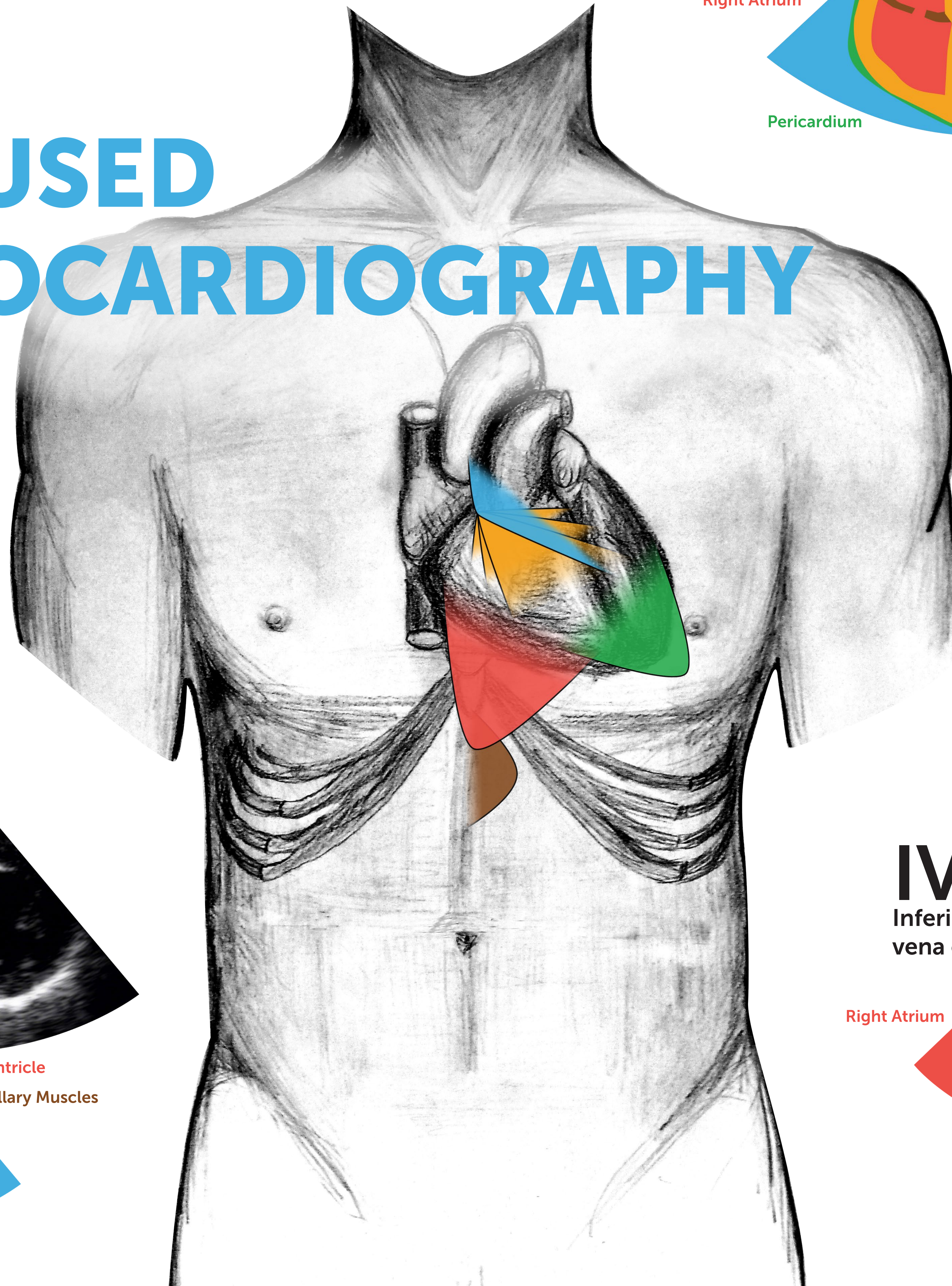

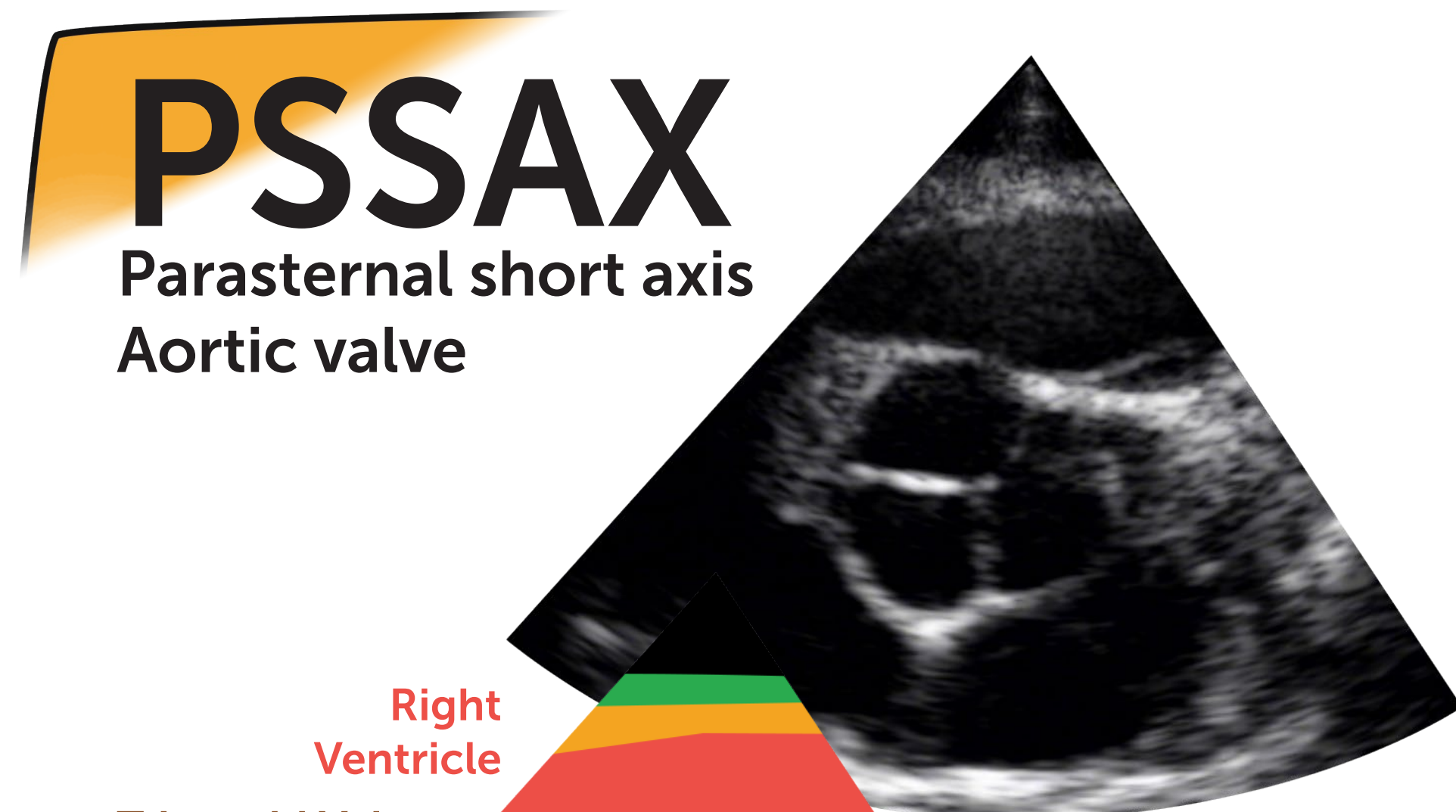

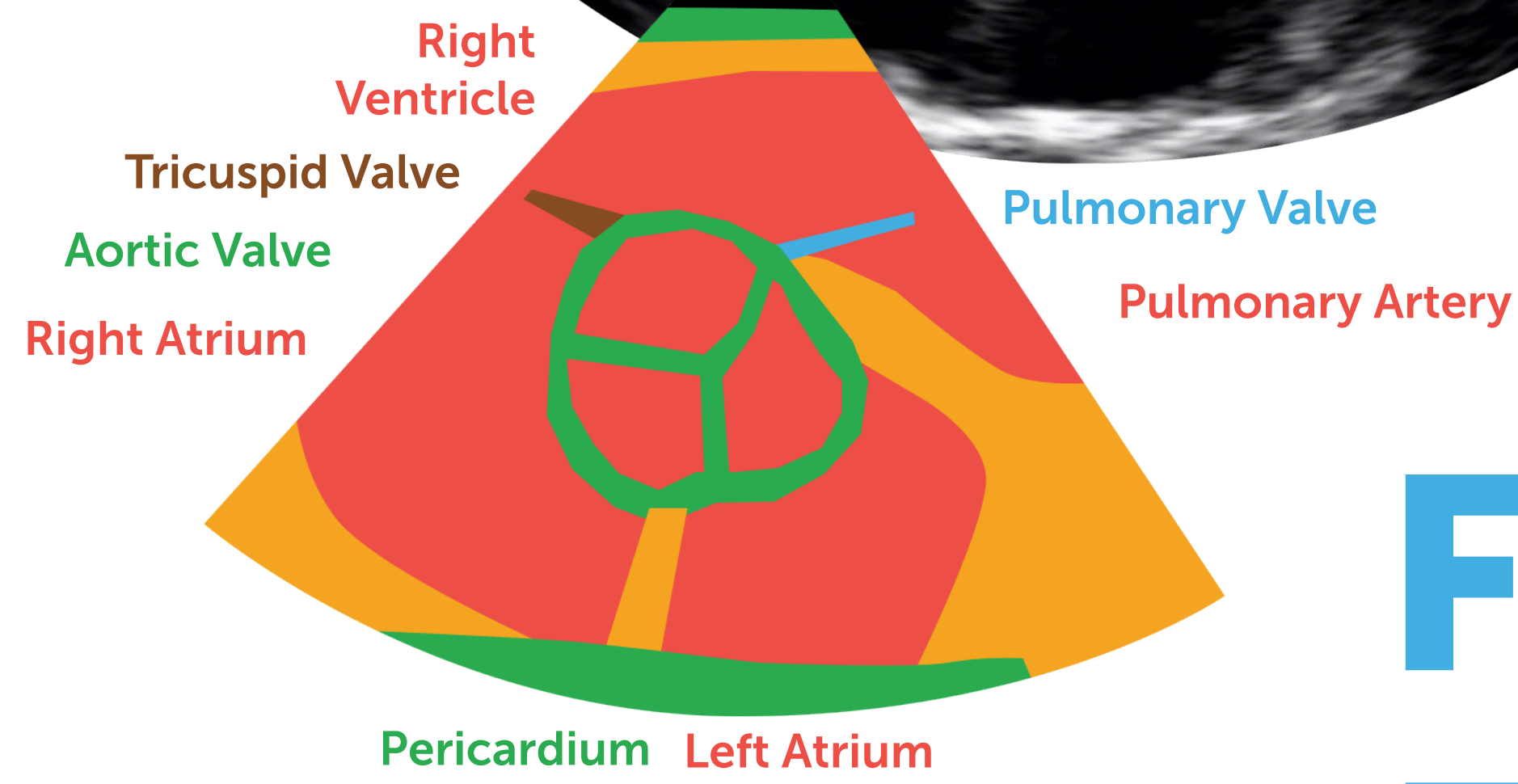

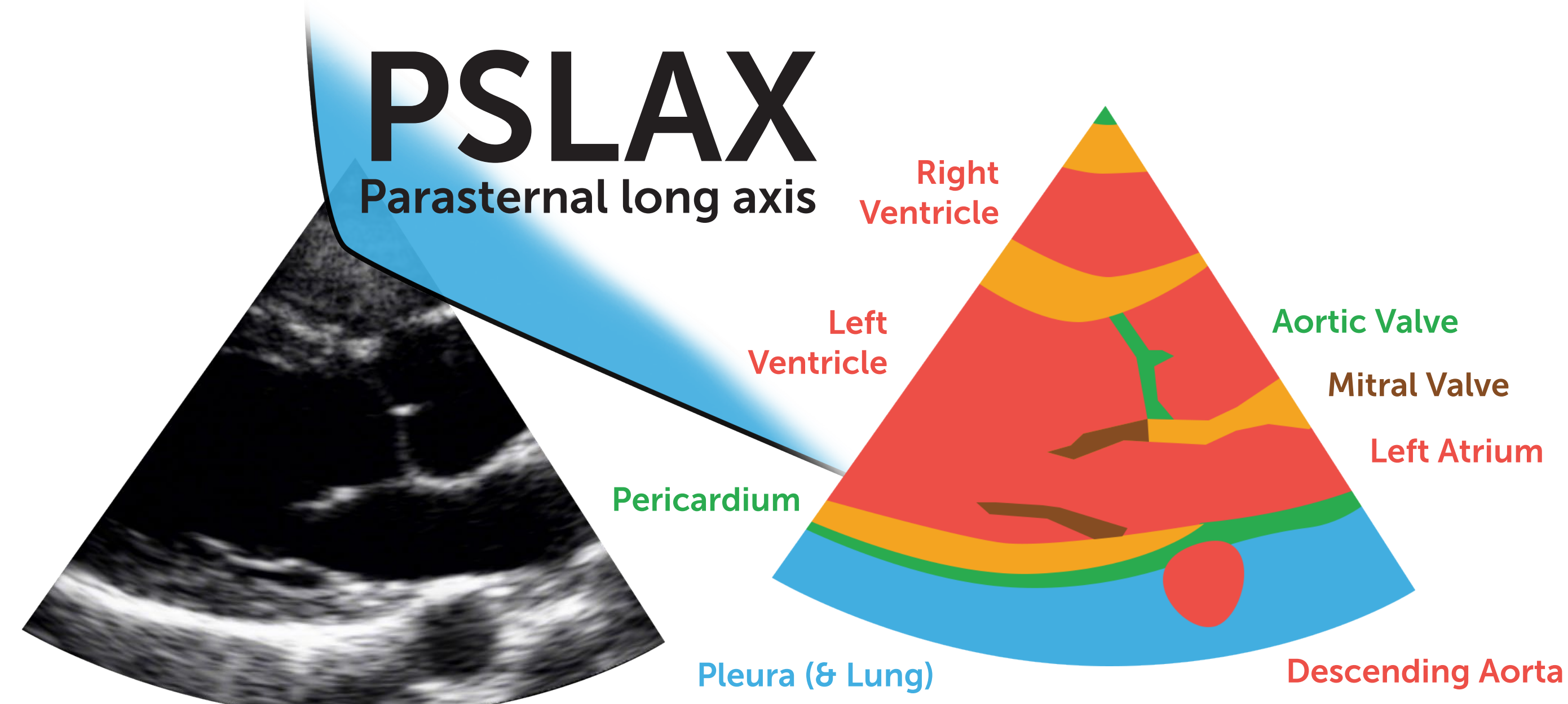

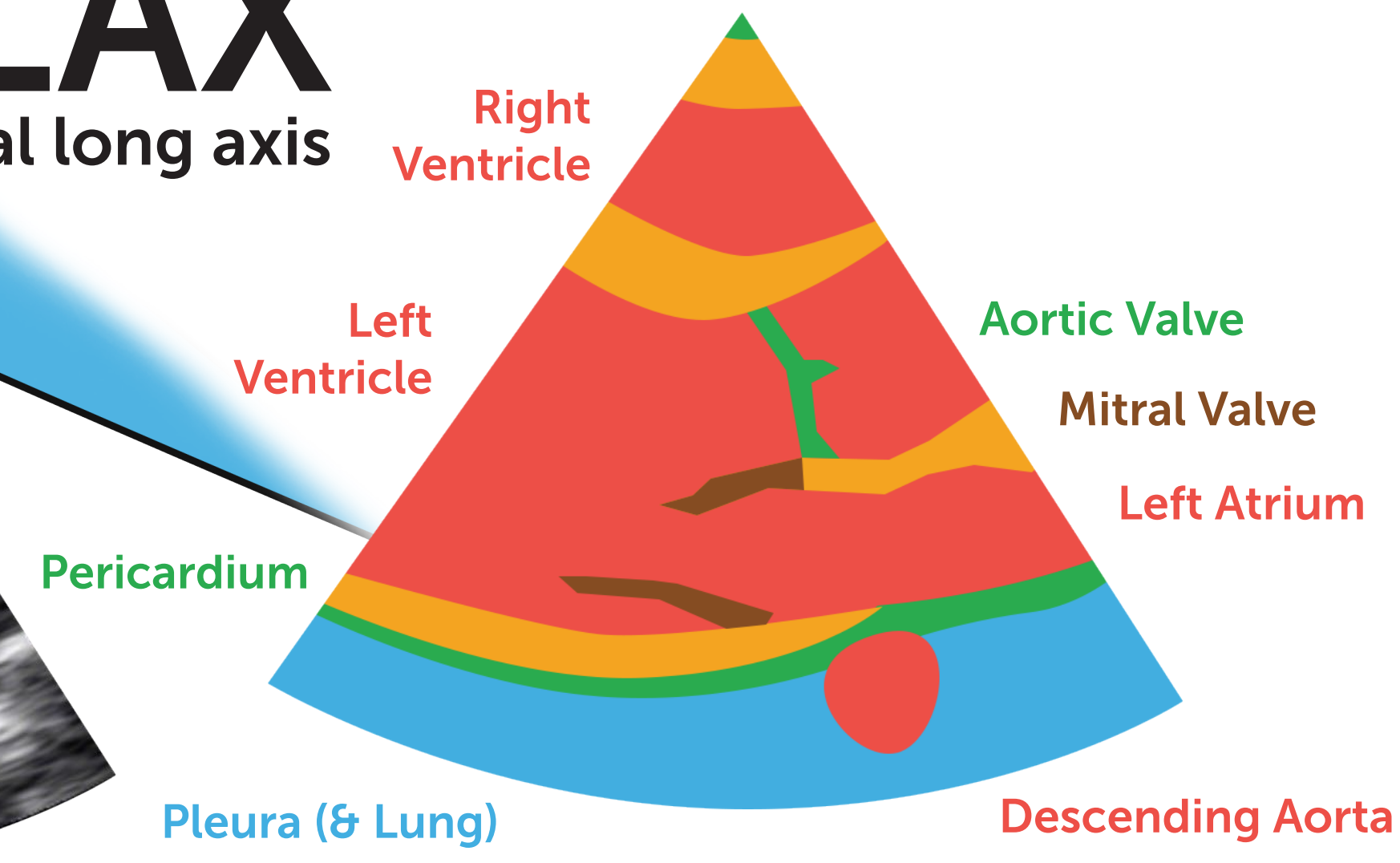

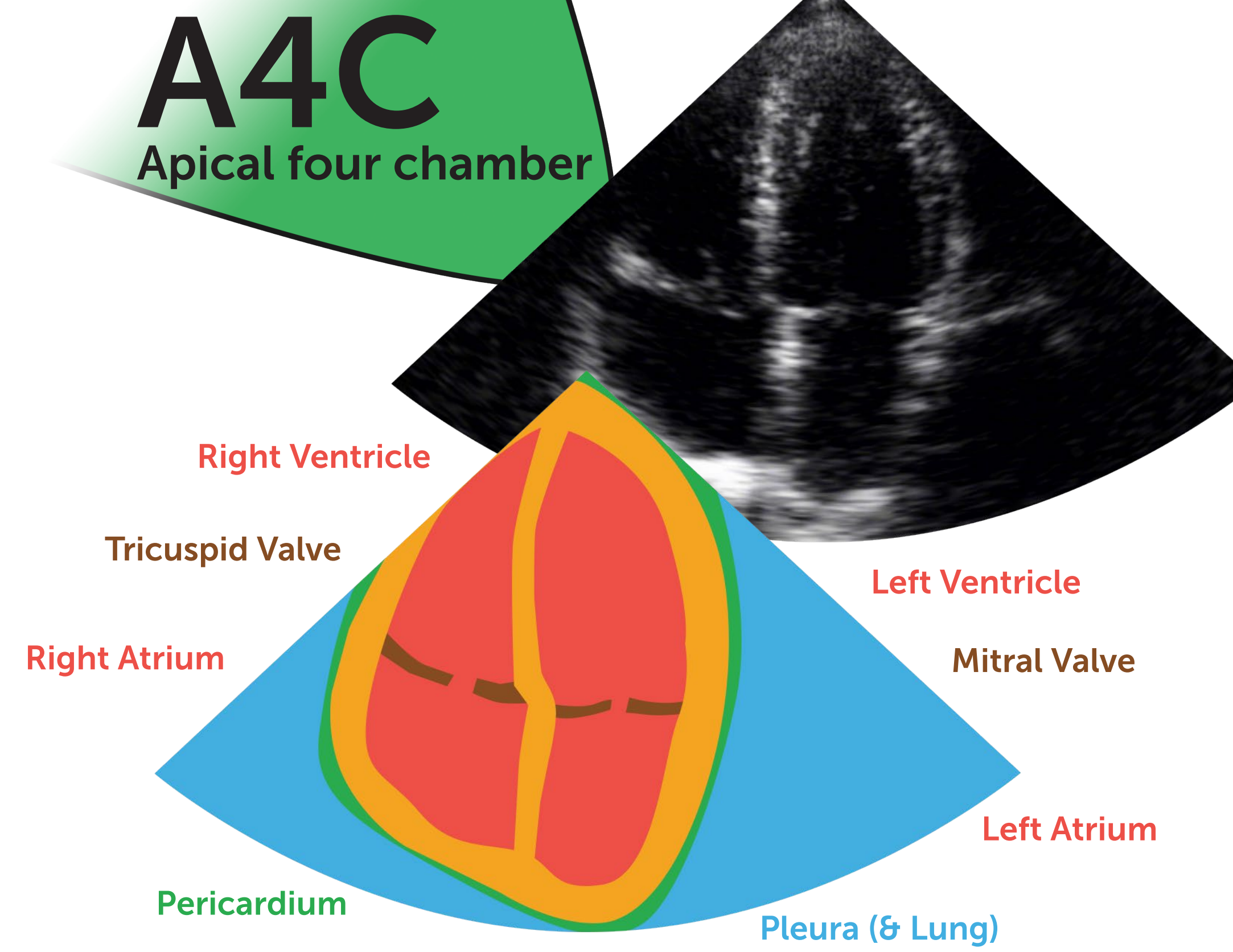

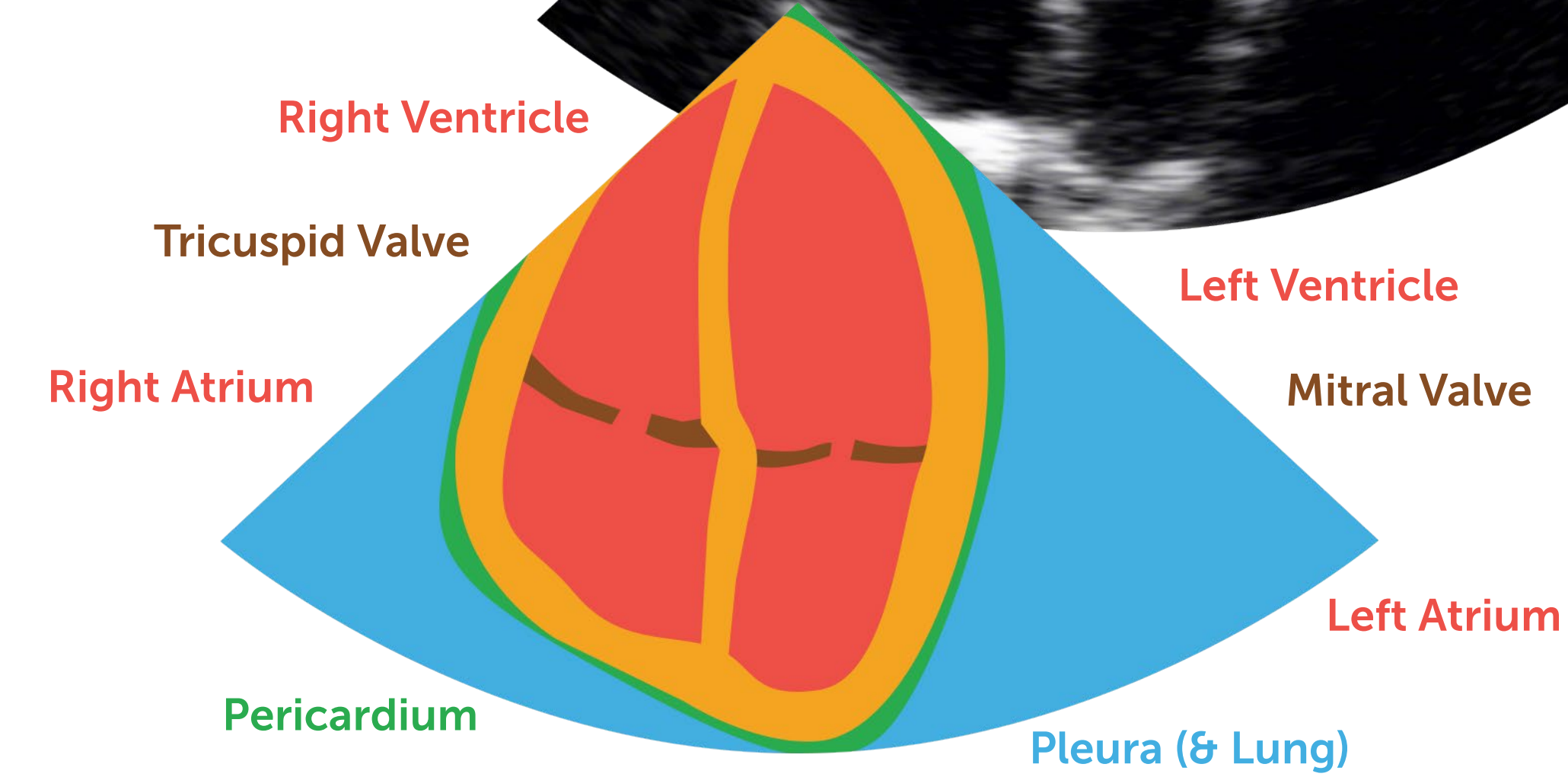

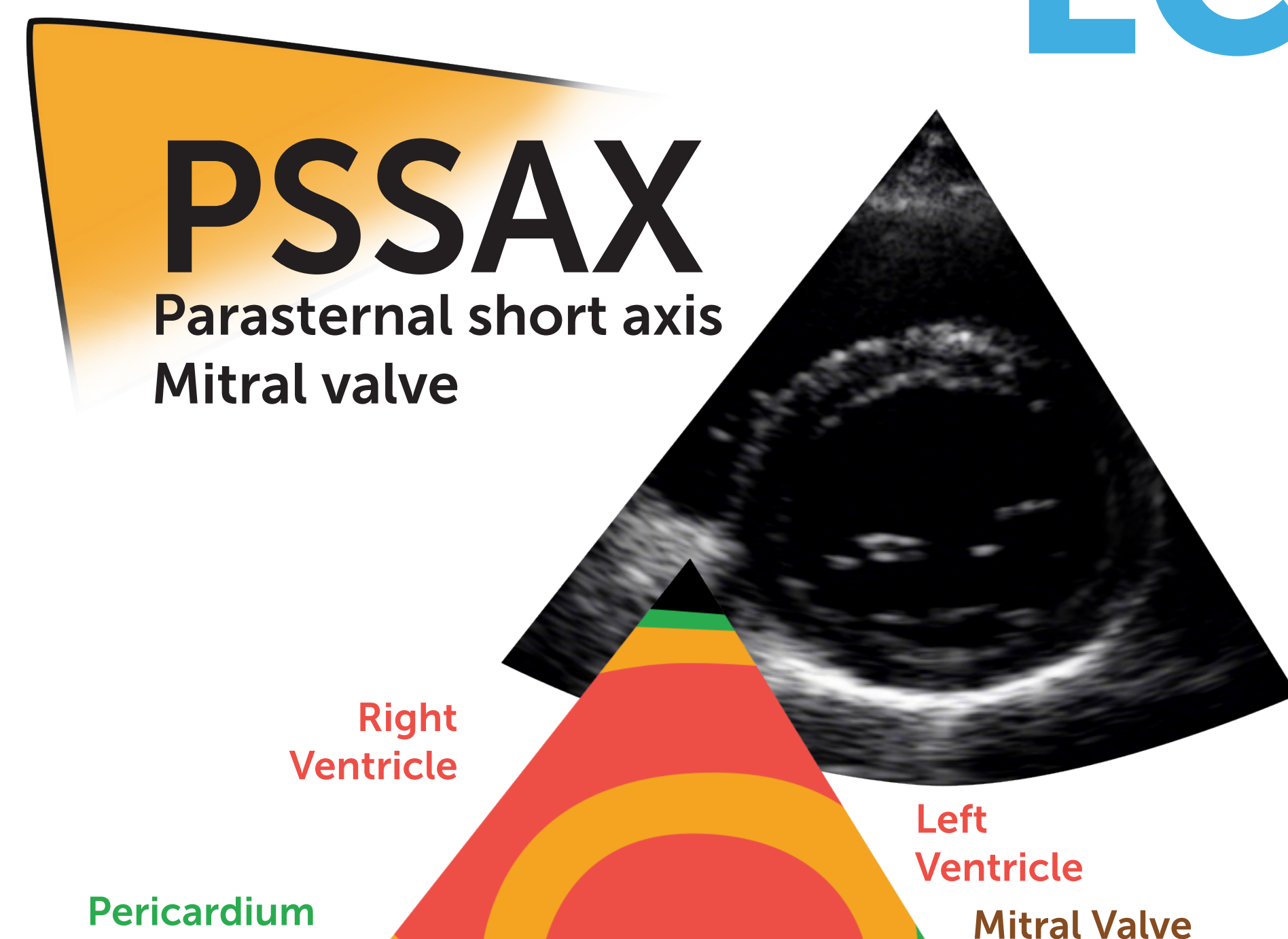

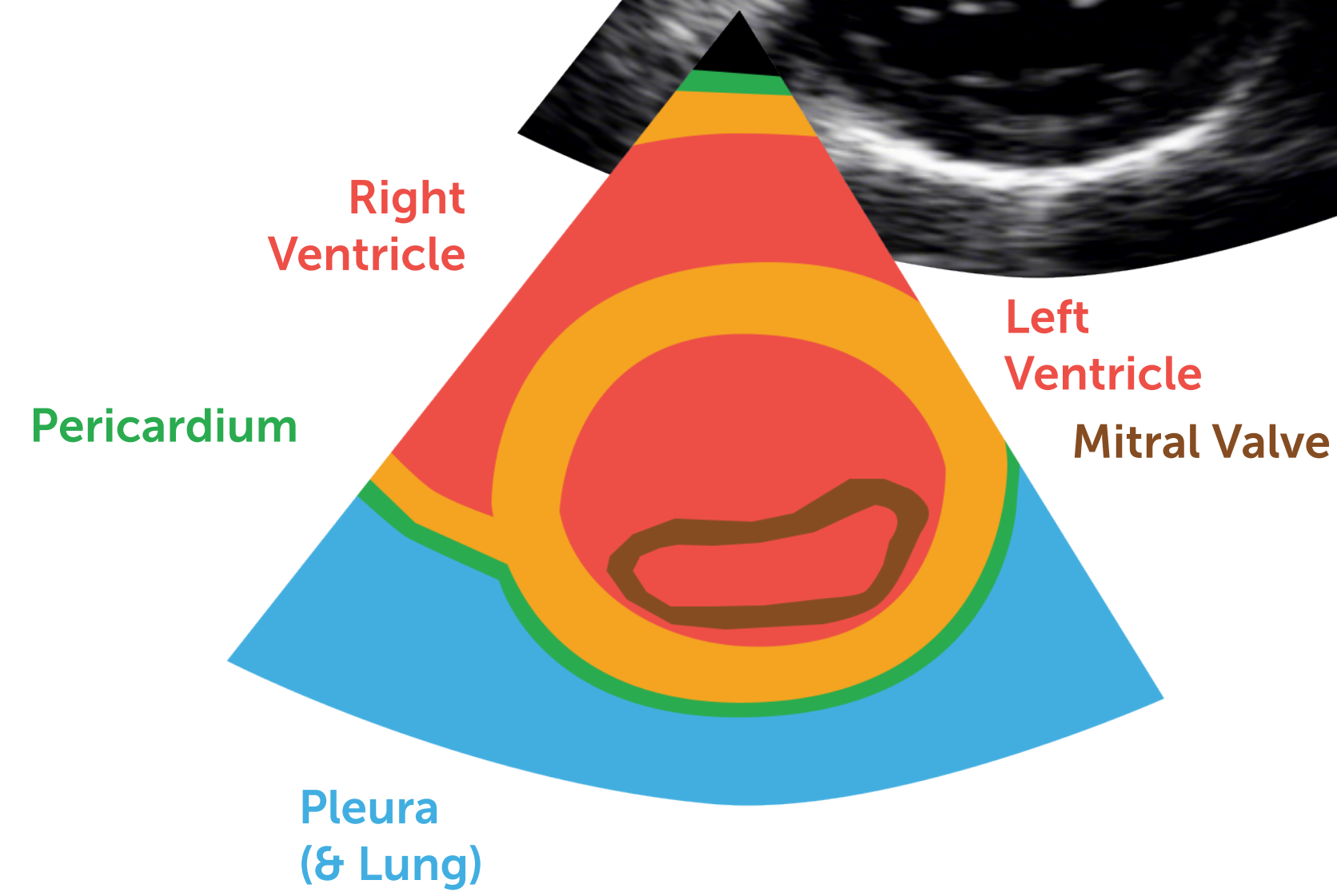

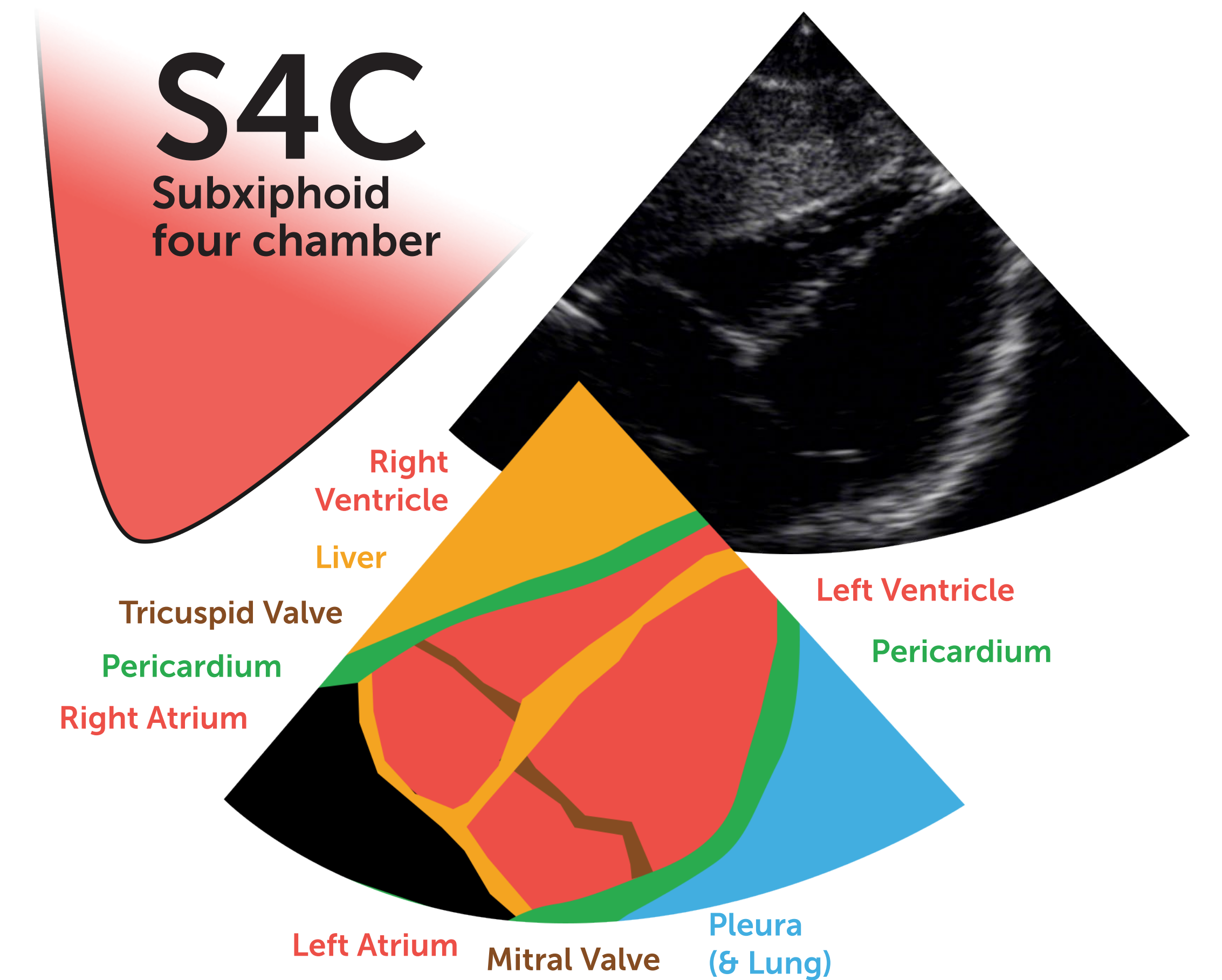

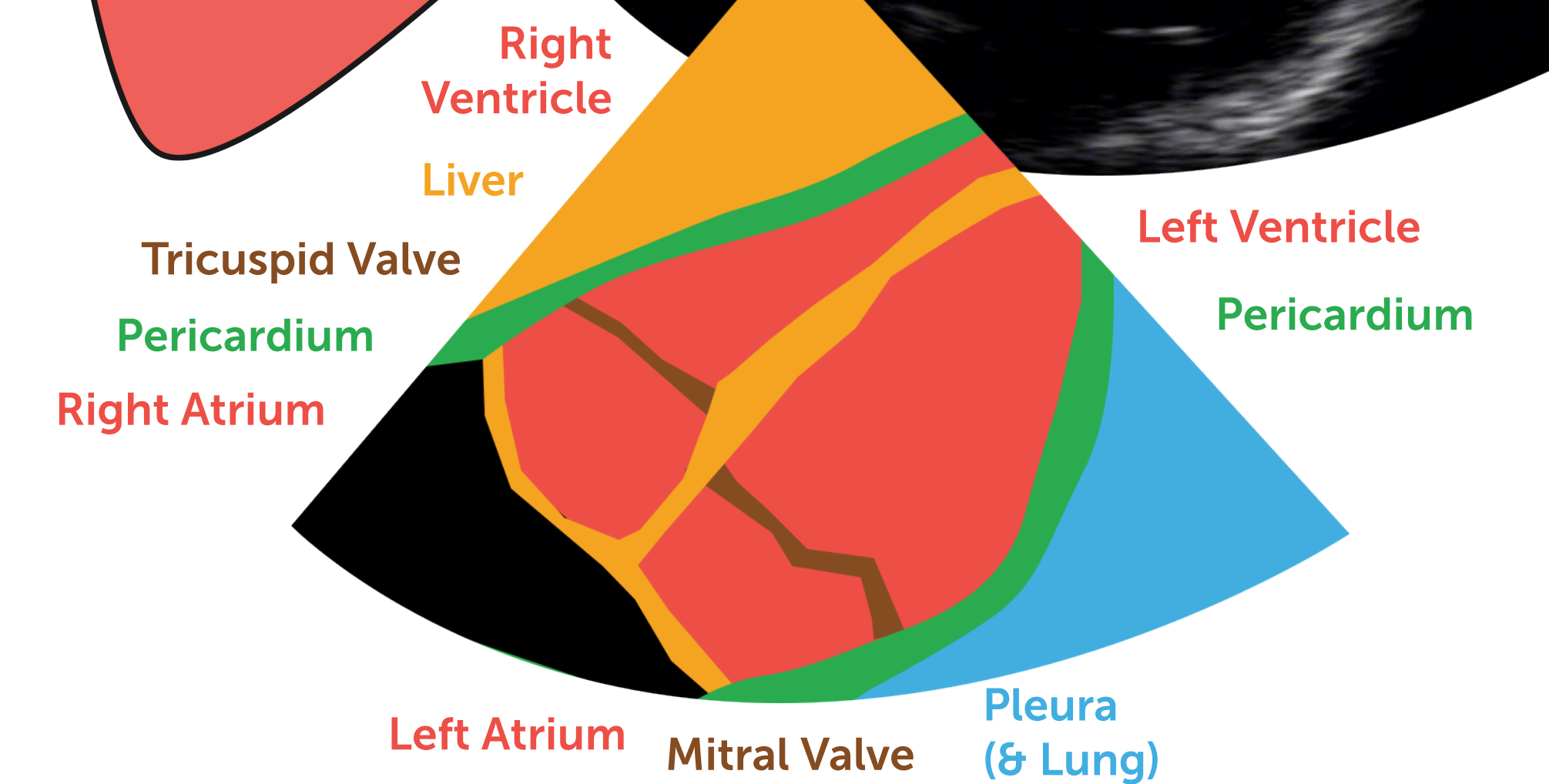

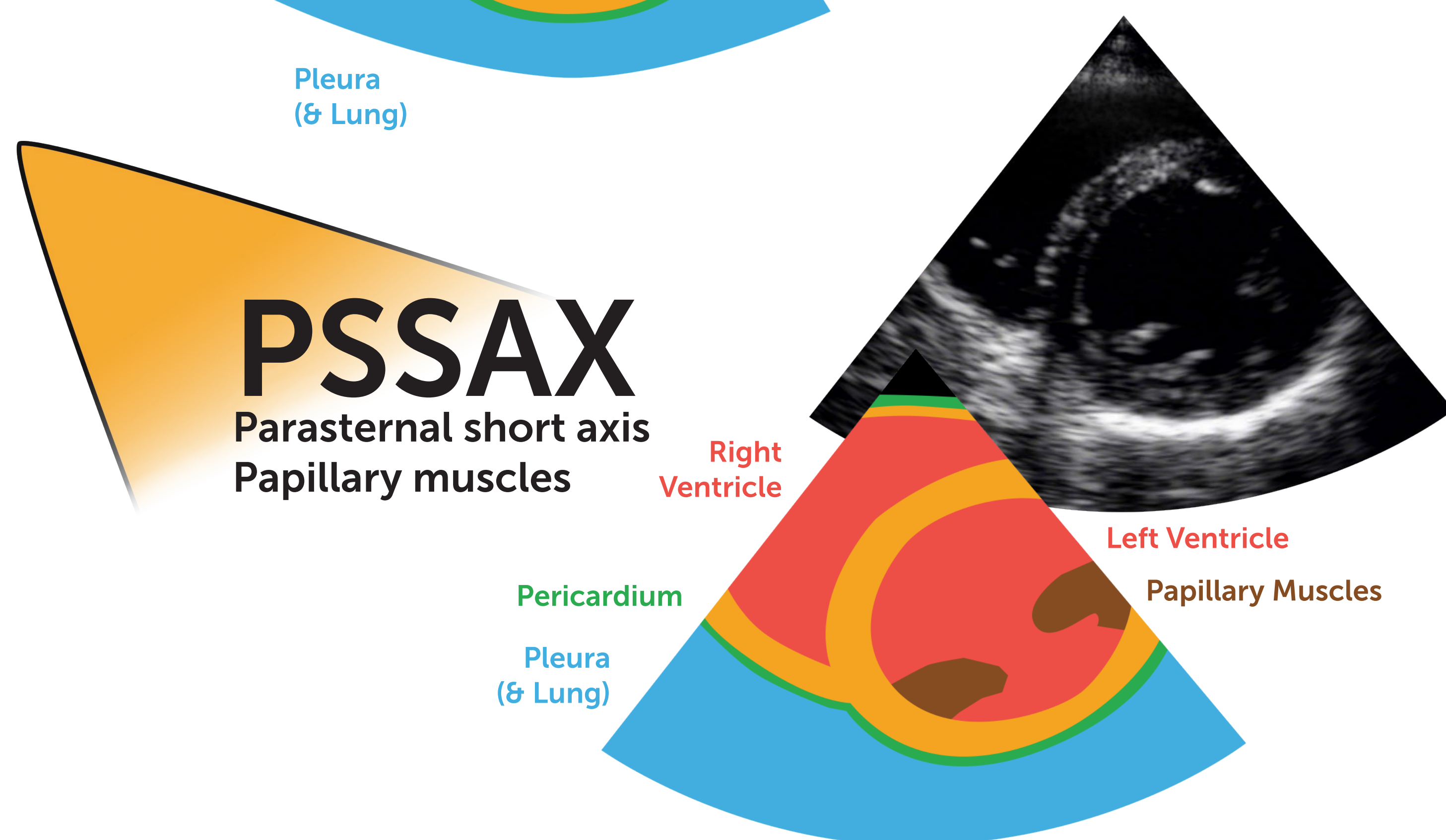

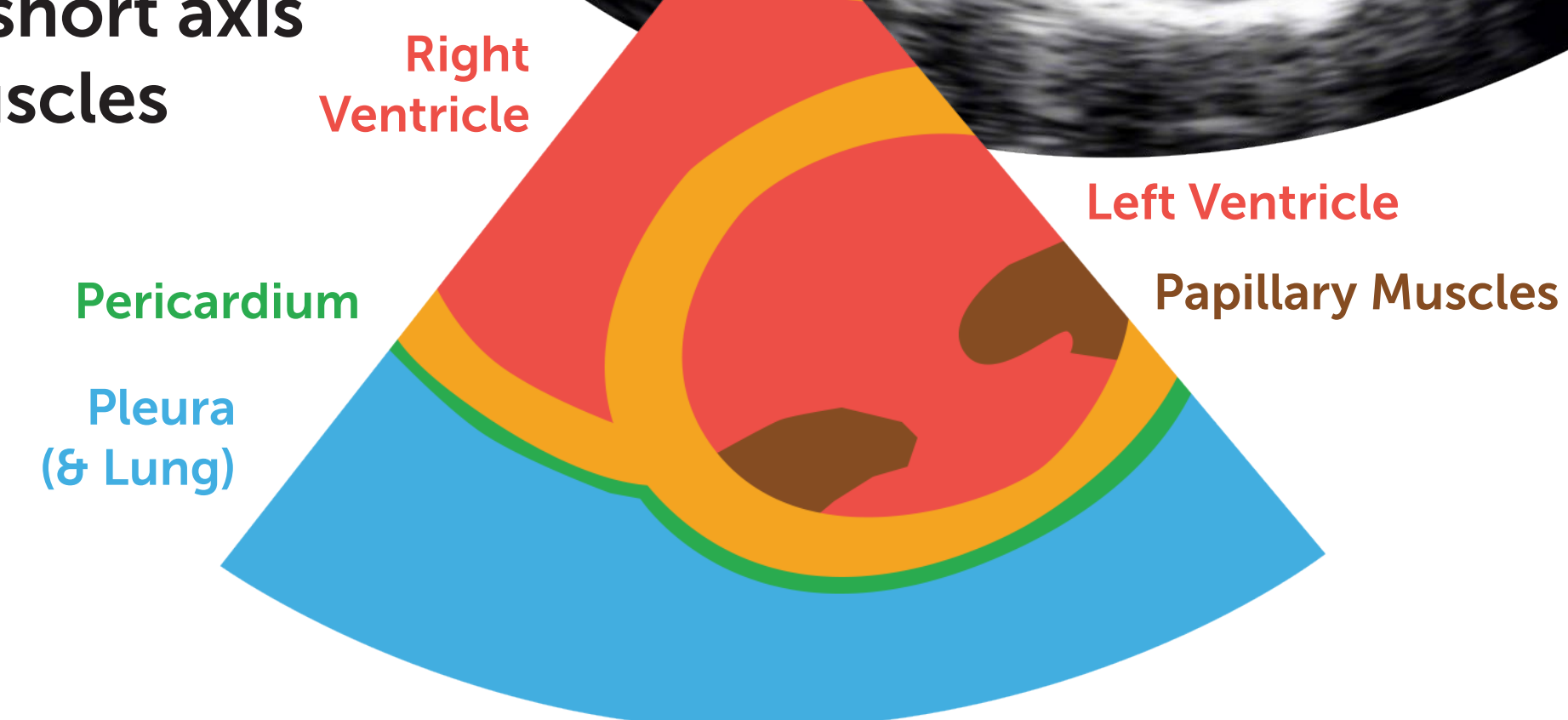

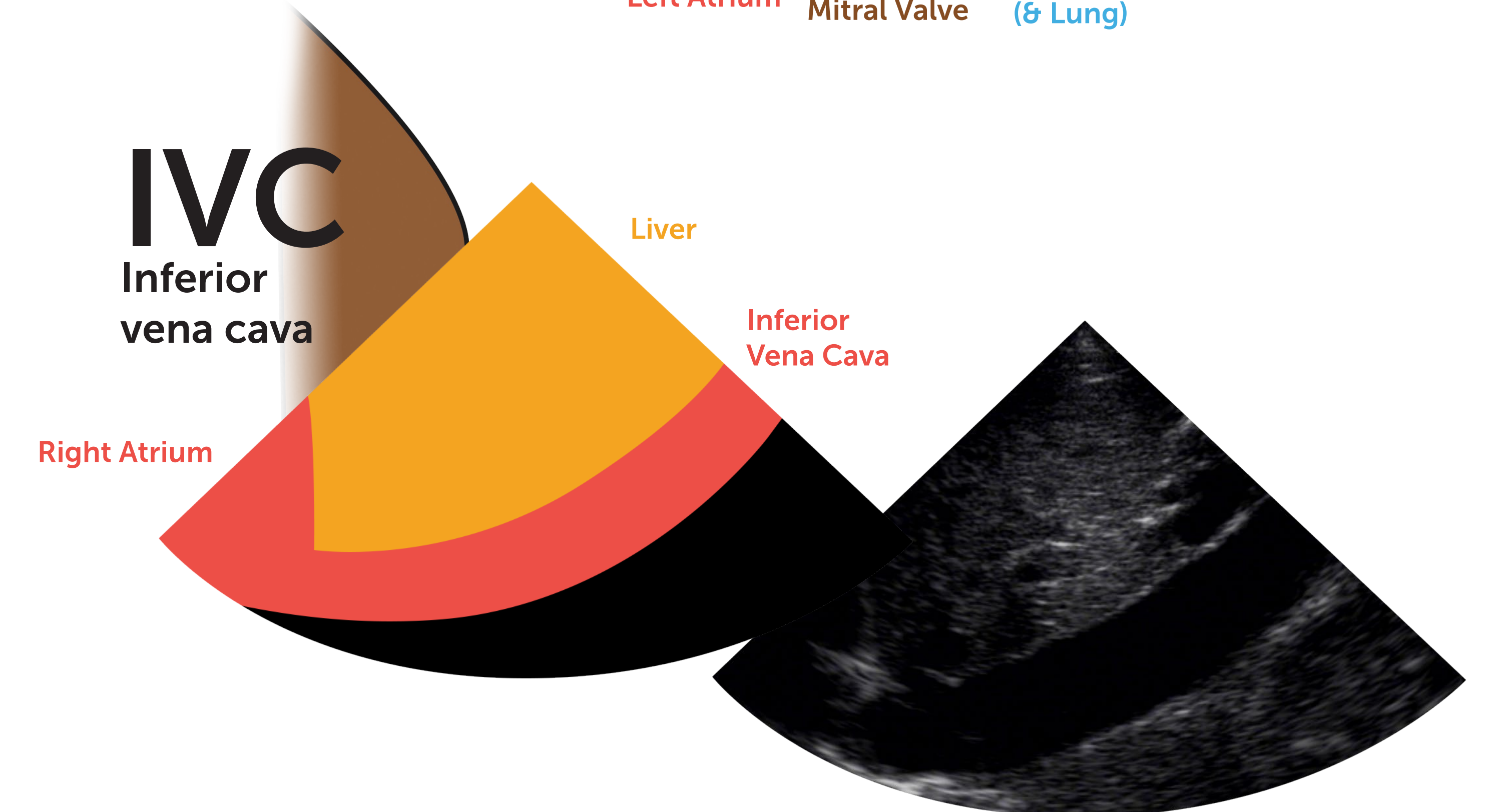

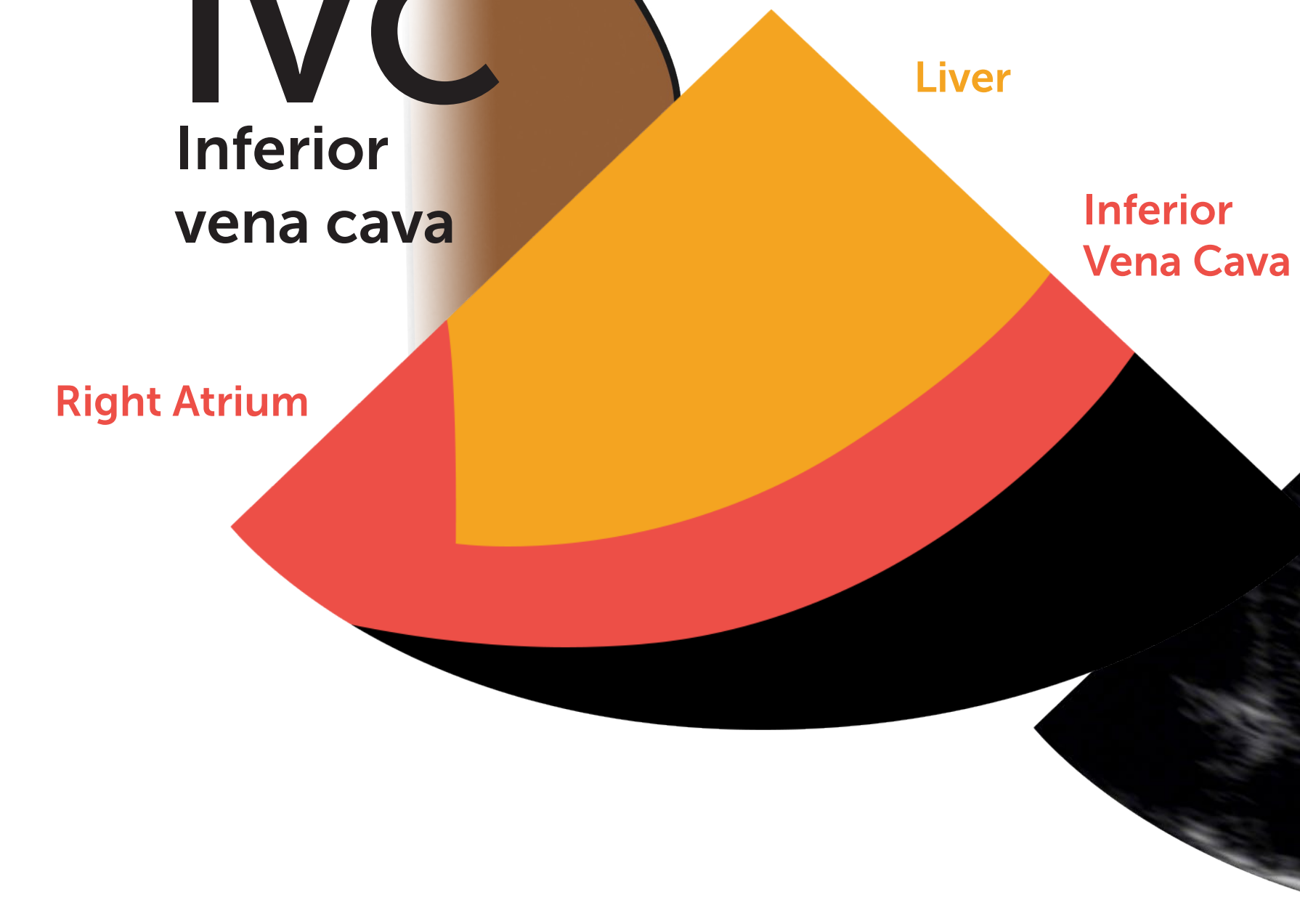

How

TO FIND THE FLUID

Always fan through the whole three-dimensional organ or space.



Areas **marked like this** show the most common spaces for free abdominal fluid. Fluid (in case of trauma, most likely blood) can also be present in other spaces.



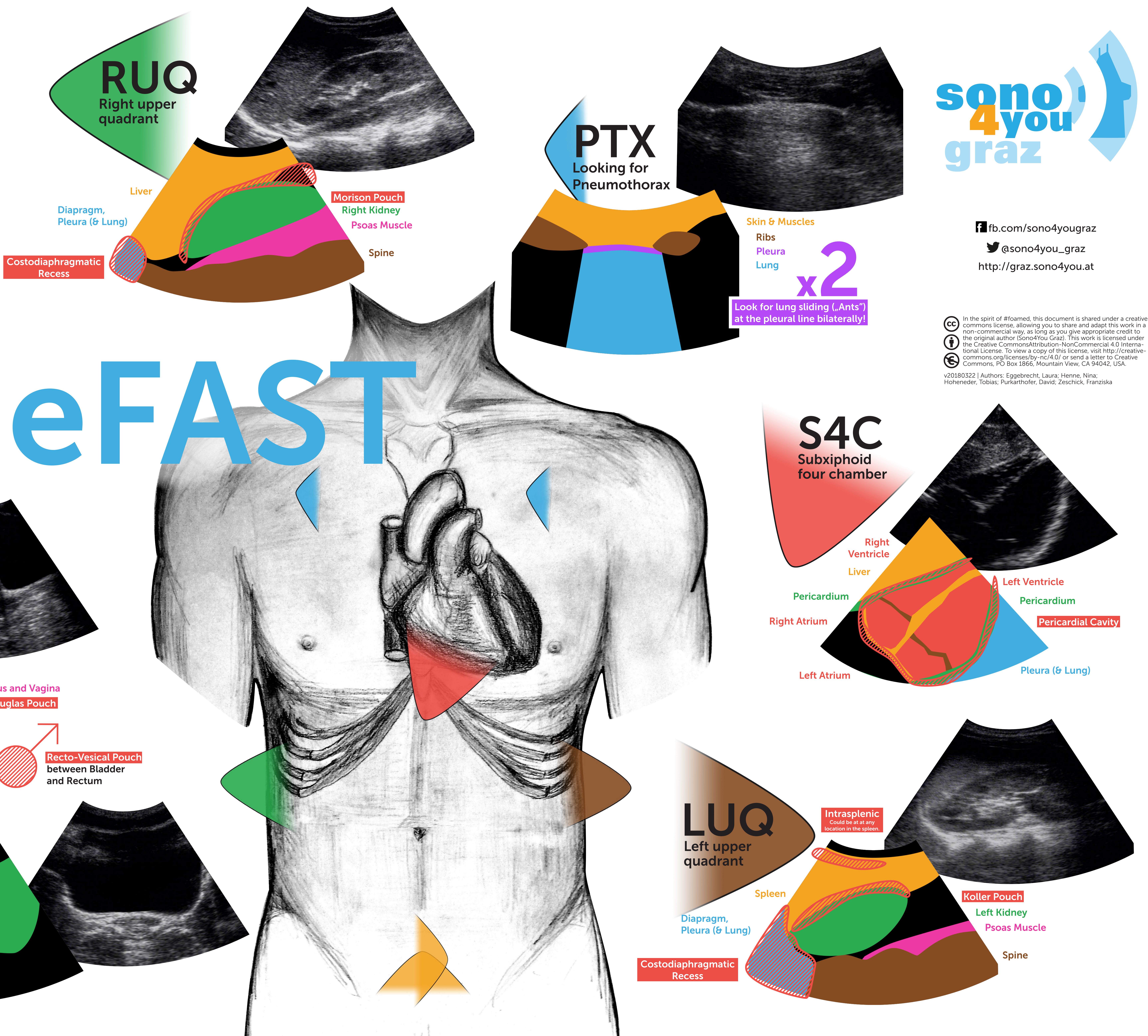

fb.com/sono4yougraz

@sono4you_graz

http://graz.sono4you.at

In the spirit of #foamed, this document is shared under a creative commons license, allowing you to share and adapt this work in a non-commercial way, as long as you give appropriate credit to the original author (Sono4You Graz). This work is licensed under the Creative Commons Attribution-NonCommercial 4.0 International License. To view a copy of this license, visit <http://creativecommons.org/licenses/by-nc/4.0/> or send a letter to Creative Commons, PO Box 1866, Mountain View, CA 94042, USA.

v20180322 | Authors: Eggebrecht, Laura; Henne, Nina; Hoheneder, Tobias; Purkarthofer, David; Zeschick, Franziska